ROYAL LONDON OPHTHALMIC HOSPITAL

The Royal London Ophthalmic Hospital Reports.

1914.

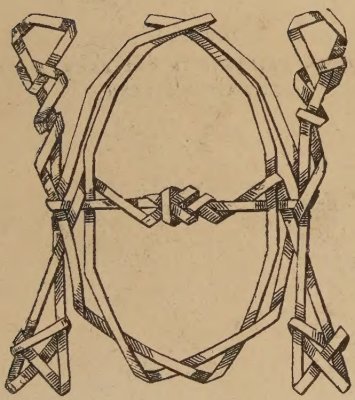

VOLUME NINETEEN.

LONDON:

J. & A. CHURCHILL, 7, GREAT MARLBOROUGH STREET.

LONDON:
HARRISON AND SONS, PRINTERS IN ORDINARY TO HIS MAJESTY,
ST. MARTIN'S LANE.

CONTENTS

OF

THE NINETEENTH VOLUME.

PART I.

PAGE

1. THOMAS YOUNG (with Portrait) 1
2. E. NETTLESHIP, F.R.S., and A. C. HUDSON, On a Case of Blindness from Optic Neuritis without Intracranial Disease, in a Pedigree Bull. Several Cases, probably of the same kind, in other Members of the Pedigree. References to other Cases of Amaurosis in Domesticated Animals..... 12
3. J. B. LAWFORD, Note on Hereditary Primary Glaucoma 42
4. GEORGE COATS, Pathology of Obstruction of the Central Artery of the Retina (Illustrated) 45
5. GEORGE COATS, On the Preservation of Visual Field after Obstruction of the Central Artery of the Retina..... 71
6. GEORGE COATS, Visible Anastomoses on the Papilla after Obstruction of the Central Artery 78
7. A. C. HUDSON, A Note on a Simple Method of Cataloguing Museum Specimens 82
8. A. C. HUDSON, Cataract Extraction with Peripheral Iridectomy 84
9. FRANK MOXON, M.B., B.S., Durham, Chief Clinical Assistant, Some Remarks, with Statistics, on the Treatment of 1,305 London County Council School Children at Moorfields Eye Hospital 92
10. J. H. PARSONS, The Perception of a Luminous Point.—Part II..... 104

PART II.

11. The late E. NETTLESHIP, F.R.C.S., F.R.S., A Note on the Progress of Some Cases of Retinitis Pigmentosa Sine Pigmento and of Retinitis Punctata Albescens 123
12. C. H. USHER, On the Inheritance of Retinitis Pigmentosa, with Notes of Cases 130
13. R. AFFLECK GREEVES, Curator, Primary New Growths of the Lacrymal Gland (Illustrated) 237
14. J. HERBERT PARSONS, The Visual Discrimination of Two Points.... 264
15. J. HERBERT PARSONS, The Influence of Illumination on Visual Acuity 274
16. A. C. HUDSON, I. The Surgical Treatment of Corneal Ulcer and its Complications, with Special Reference to Operation for Anterior Synechia 291

    II. Serous Detachment of the Choroid and Ciliary Body as an Accompaniment of Perforating Lesions of the Eyeball 301

PART III.

PAGE

17. JOHN CUNNINGHAM SAUNDERS (with portrait)..... 311

18. The late E. NETTLESHIP, F.R.C.S., F.R.S. (material arranged by C. H. USHER), A Pedigree of Colour-blindness including two Colour-blind Females 319

19. CHARLES GOULDEN, M.A., M.D., M.C., F.R.C.S., Inflammation of the Uveal Tract Secondary to Infection of Mucous Membranes.. 328

20. J. HERBERT PARSONS, The Influence of Lateral Illumination on Visual Acuity..... 376

21. GEORGE COATS, Two Instances of Congenital Abnormality in the Dog (Illustrated).
I. Congenital Central Cataract in two Fox Terriers belonging to one Litter 385
II. Bilateral Failure in the Separation of the Pupillary Membrane from the Cornea, and Partial Albinism, in a Bull Terrier 391

22. MALCOLM L. HEPBURN, Some Cases of Deep Inflammatory Deposits in the Choroid (Illustrated)..... 398

23. R. FOSTER MOORE (Lang Research Scholar), Four Cases of Melanoma of the Choroid, with a Pathological Examination in one Case; and one Case of Unusual Chronicity, after Dissemination of a Melanotic Sarcoma had occurred (Illustrated) 411

24. R. AFFLECK GREEVES (Curator), Two Unusual Forms of Congenital Abnormality reported Pathologically (Illustrated).
I. Congenital Displacement of the Lens with Corectopia 428
II. Corneal Dermoid associated with Congenital Anterior Staphyloma 437

Index to Volume XIX 443

Digitized by the Internet Archive
in 2026

https://archive.org/details/british-journal-of-ophthalmology_1914_19_contents

Frontispiece.]

THOMAS YOUNG.